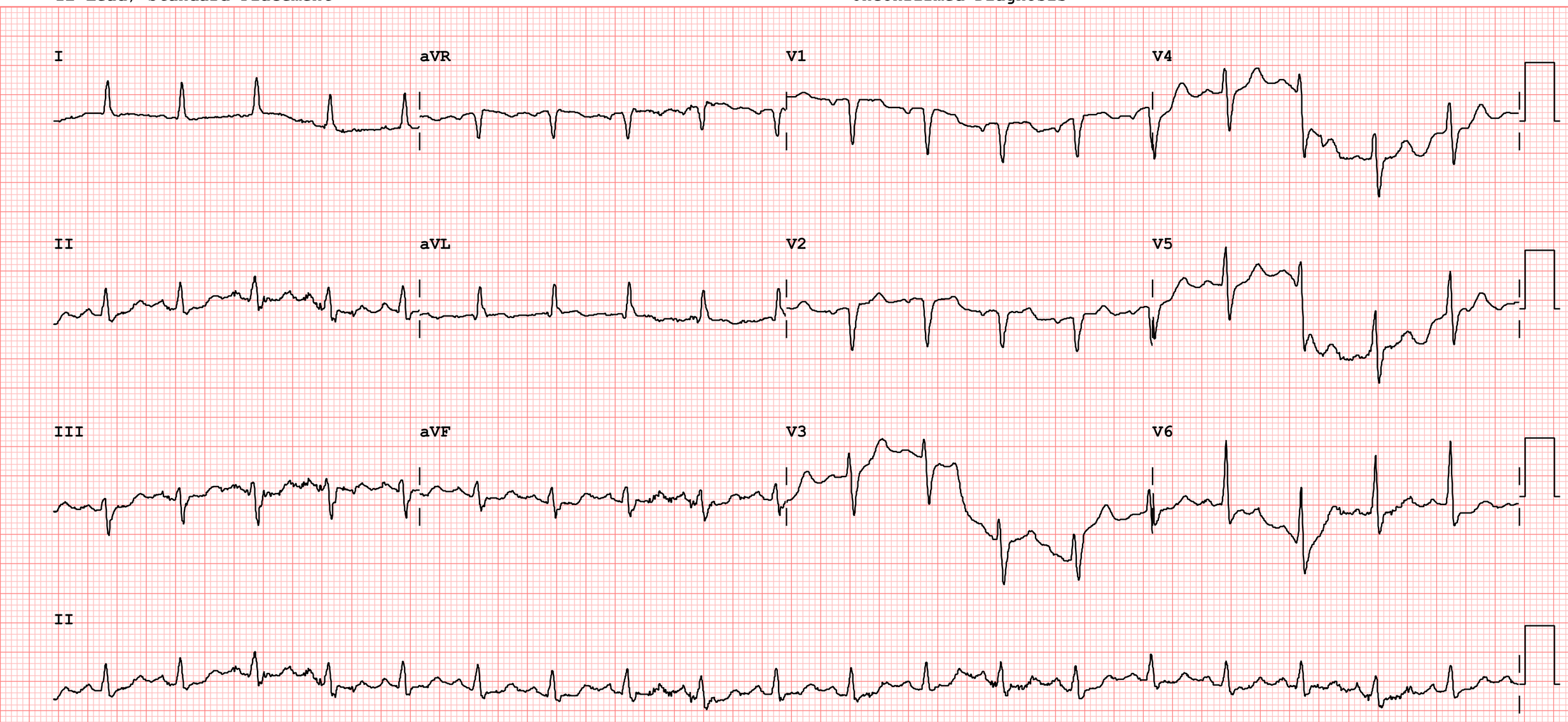
LINGALA PHOOLADEVI 07/06/2024 17:52:01

77 Years Female SRINIVASA HEART CENTRE,HNK,WGL.

Rate	117	. SINUS TACHYCARDIA.....rate> 99
RR	513	. PROBABLE LEFT ATRIAL ENLARGEMENT.....P >50mS, <-0.10mV V1
PR	158	. BORDERLINE LOW VOLTAGE, EXTREMITY LEADS.....all extremity leads <0.6mV
QRSD	98	. ANTEROSEPTAL INFARCT, OLD.....Q >40mS, V1-V2
QT	318	. BORDERLINE ST DEPRESSION, LATERAL LEADS.....ST <-0.07mV, I aVL V5 V6
QTcB	444	. BASELINE WANDER IN LEAD(S) V6
QTcF	397	
--AXIS--		
P	79	
QRS	-1	
T	89	

- ABNORMAL ECG -

12 Lead; Standard Placement Unconfirmed Diagnosis



Device: Speed: 25 mm/sec Limb: 10 mm/mV Chest: 10.0 mm/mV F 60~ 0.15-150 Hz 100B CL P?